

## **Linfangioleiomiomatosis. Reporte de 2 casos y revisión de la literatura**

Anexos:

Figura 1:

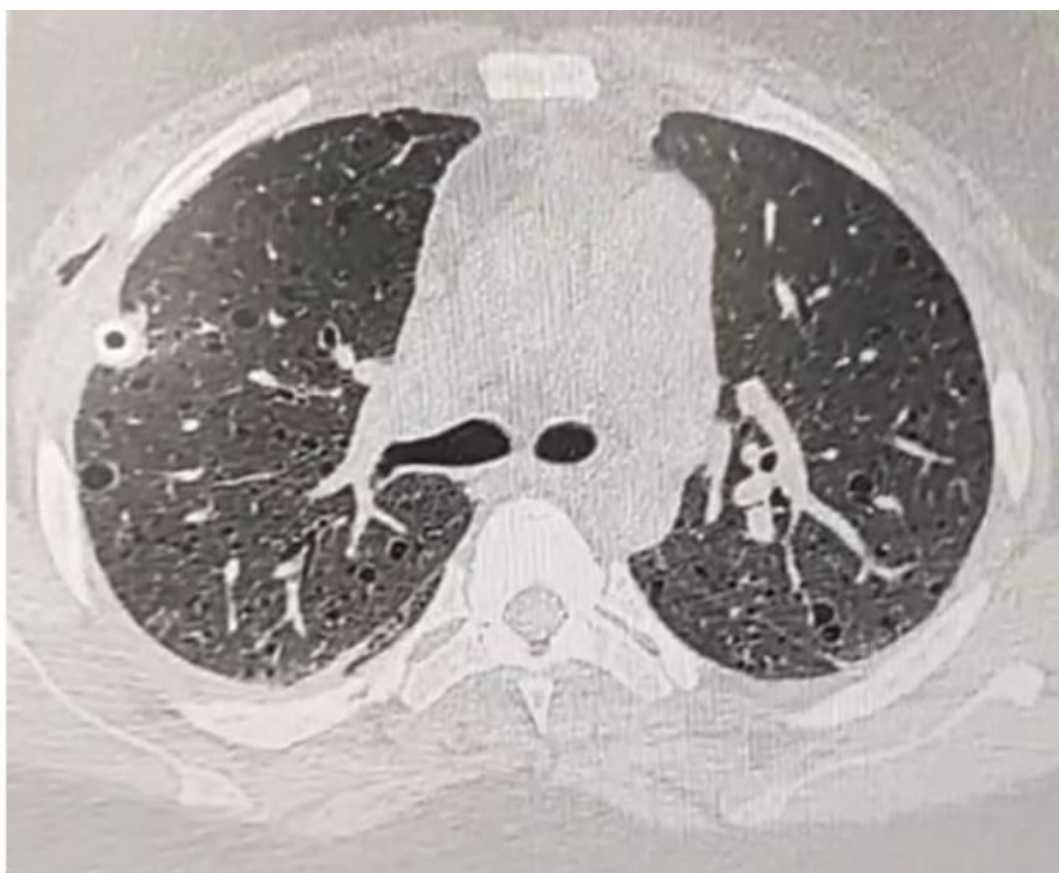

Figura 2:

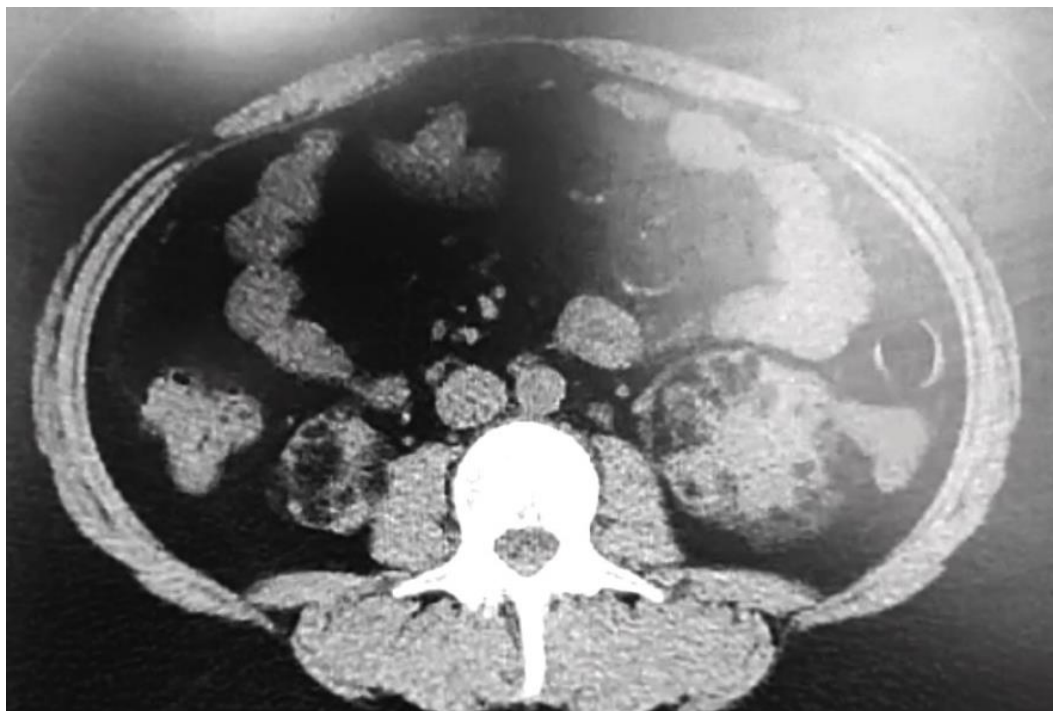

Figura 3:

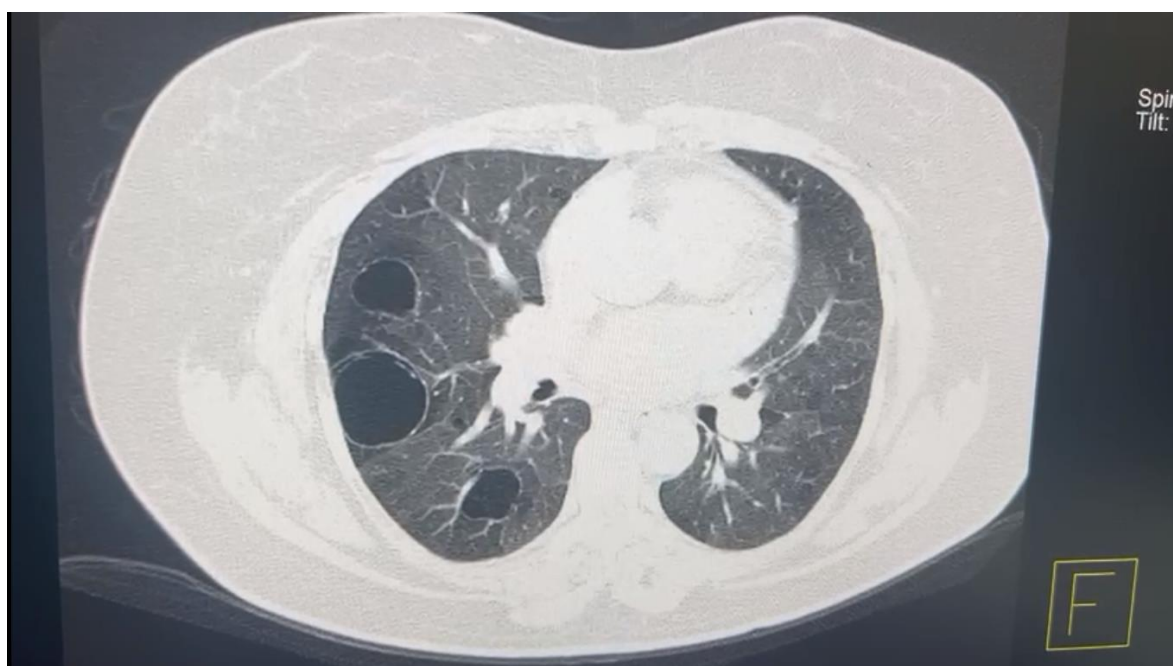

Figura 4:

